Peroral submucosal endoscopic stricturotomy – a novel third-space approach for a complex anastomotic stricture



There are various options for the endoscopic treatment of benign anastomotic strictures of the esophagus, including balloon dilation or self-expanding metal stents. For complex refractory strictures, endoscopic radial incision (ERI) has been proposed [1].

In our video case, we demonstrate the third-space endoscopic treatment of a complex, angulated, and subtotal anastomotic stricture in a 67-year-old patient following neoadjuvant radiochemotherapy and total esophagectomy due to squamous cell carcinoma (SCC, pT1b). Recurrent balloon dilations had been unsuccessful and placement of a fully covered metal stent did not retain luminal restoration. He was referred to our unit for further treatment, but because of the complex nature of the stricture, ERI was deemed not feasible. A thirdspace approach, per-oral submucosal endoscopic stricturotomy, to enhance stricturotomy was performed (> Video 1). First, a short submucosal tunnel was dissected adjacent to the stricture. After tunnel dissection, a complete stricturot-

omy, including the mucosa and the fibromuscular bridge, was done. Finally, a wide opening of the anastomotic stricture with endoscopic passage towards the gastric pull-up was achieved. Initial tunneling made the depth and extent of stricturotomy more visible. Third-space endoscopic techniques have been successfully implemented to treat endoluminal obstruction, including peroral endoscopic tunneling for restoration of the esophagus (POETRE) and endoscopic tunneled stricturotomy [2,3]. Peroral submucosal endoscopic stricturotomy, as proposed here, may be a safe and effective approach for treating subtotal anastomotic strictures of the esophagus.

Endoscopy_UCTN_Code_TTT_1AO_2AN

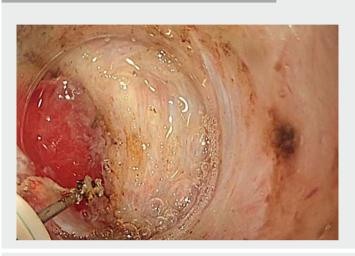



Competing interests

The authors declare that they have no conflict of interest.

The authors

Alanna Ebigbo, Sandra Nagl, Markus W. Scheppach, Helmut Messmann Department of Gastroenterology, University

Hospital Augsburg, Augsburg, Germany

Corresponding author

Alanna Ebigbo, MD

Department of Gastroenterology, University Hospital Augsburg, Stenglinstr. 2, 86156 Augsburg, Germany alanna.ebigbo@gmx.de

References

 Muto M, Ezoe Y, Yano T et al. Usefulness of endoscopic radial incision and cutting method for refractory esophagogastric anastomotic stricture (with video). Gastrointest Endosc 2012; 75: 965–972. doi:10.1016/j. gie.2012.01.012

- [2] de Moura DTH, Jirapinyo P, Aihara H et al. Endoscopic tunneled stricturotomy in the treatment of stenosis after sleeve gastrectomy. VideoGIE 2019; 4: 68–71. doi:10.1016/j.vgie.2018.09.013
- [3] Wagh MS, Draganov PV. Per-oral endoscopic tunneling for restoration of the esophagus: a novel endoscopic submucosal dissection technique for therapy of complete esophageal obstruction. Gastrointest Endosc 2017; 85: 722–727. doi:10.1016/j. gie.2016.08.035

Bibliography

Endoscopy 2023; 55: E656 DOI 10.1055/a-2063-3465 ISSN 0013-726X © 2023. The Author(s). This is an open access article published by Thieme under the terms of the Creative Commons Attribution License, permitting unrestricted use, distribution, and reproduction so long as the original work is properly cited. (https://creativecommons.org/licenses/by/4.0/) Georg Thieme Verlag KG, Rüdigerstraße 14, 70469 Stuttgart, Germany

