

## Acute transverse myelitis and psoriasiform dermatitis associated with Sjogren's syndrome: a case report

Carolin Kurz, Silke Wunderlich, Derek Spieler, Benedikt J. Schwaiger, Christian Andres, Claudia Traidl-Hoffmann, Rüdiger Ilg

### Angaben zur Veröffentlichung / Publication details:

Kurz, Carolin, Silke Wunderlich, Derek Spieler, Benedikt J. Schwaiger, Christian Andres, Claudia Traidl-Hoffmann, and Rüdiger Ilg. 2014. "Acute transverse myelitis and psoriasiform dermatitis associated with Sjogren's syndrome: a case report." *BMC Research Notes* 7 (1): 580. <https://doi.org/10.1186/1756-0500-7-580>.

**CASE REPORT**

**Open Access**

# Acute transverse myelitis and psoriasiform dermatitis associated with Sjogren's syndrome: a case report

Carolyn Kurz<sup>1\*</sup>, Silke Wunderlich<sup>1</sup>, Derek Spieler<sup>2</sup>, Benedikt J Schwaiger<sup>3</sup>, Christian Andres<sup>4</sup>, Claudia Traidl-Hoffmann<sup>5</sup> and Rüdiger Ilg<sup>1</sup>

## Abstract

**Background:** Clinical complications of Sjogren's syndrome include myelitis and skin manifestations. There is scarce observational data and a lack of randomised controlled studies regarding the treatment of Sjogren's syndrome in the presence of such complications.

**Case presentation:** Here we report the case of a 41-year-old Caucasian female patient with biopsy-proven Sjogren's syndrome who initially presented with generalized exanthema and subsequently developed acute extensive transverse myelitis. In view of the rapid deterioration we opted for an intensive treatment using a combination of corticosteroid pulse therapy, plasmapheresis and cyclophosphamide, which we later changed to rituximab. Under that treatment the skin manifestations resolved entirely whereas transverse myelitis showed incomplete remission.

**Conclusion:** Severe neurological and dermatological complications may occur in Sjogren's syndrome. This suggests a close yet currently unclear pathogenetic relationship. Intensive immunosuppressant treatment resulted in significant improvement of both symptom clusters. Skin manifestations may precede other severe complications in Sjogren's syndrome and therefore require particular attention.

**Keywords:** Sjögren's syndrome, Sjogren's syndrome, Myelitis, Psoriasis, Psoriasiform dermatitis, Cyclophosphamide, Rituximab

## Background

Sjogren's syndrome (SS) is an autoimmune disease that primarily affects the exocrine glands and leads to keratoconjunctivitis and xerostomia [1]. Systemic manifestations may also occur including myoarthralgia, vasculitis and dermatological findings such as dry skin, urticaria or cutaneous vasculitis [1-5]. SS affects the nervous system in approximately 20% of cases and rarely causes severe complications like acute transverse myelitis [6].

The co-existence of SS and psoriasis has rarely been described before, the mutual immunological factors being unclear [7]. The management of SS with neurological or dermatological complications is still a matter of debate. However, it is known that cases with myelitis require

particularly intensive treatment [1-3,5,8]. In such cases cyclophosphamide appears to be most effective for achieving symptom remission [1-3,5]. In addition, limited experience suggests that patients with extraglandular manifestations of SS benefit from long-term treatment with rituximab [8,9].

Here we report the case of a 41-year-old female patient with biopsy-proven SS who rapidly developed severe exanthema and extensive transverse myelitis.

## Case presentation

A 41-year-old Caucasian woman was admitted to the department of dermatology with generalized maculopapular exanthema (Figure 1). Within three days she developed fatigue, headache, incomplete third cranial nerve palsy, urinary retention, paraparesis (strength 1-2/5 bilaterally) and sensory loss below level T4. Subsequently, tetraparesis (strength arms 3/5, legs 1/5) and dyspnoea with reduced

\* Correspondence: [kurz@lrz.tum.de](mailto:kurz@lrz.tum.de)

<sup>1</sup>Department of Neurology, Klinikum rechts der Isar, Technische Universität, Ismaninger Strasse 22, Munich 81675, Germany

Full list of author information is available at the end of the article



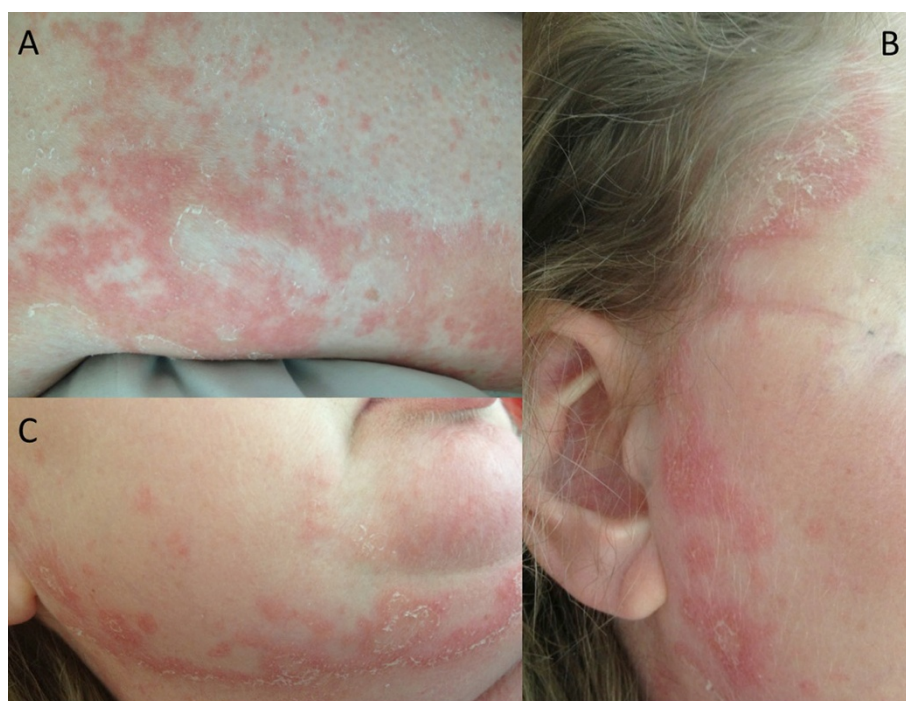

**Figure 1** Macroscopic dermatological findings: maculopustular and squamous exanthema of the entire integument. (A) Left leg (B) cheek and forehead (C) chin.

lung capacity emerged. In her past medical history SS had been suspected since the patient had suffered from xerophthalmia, xerostomia and myoarthralgias since the late 1990's and SS-A-antibodies had been tested positive. The patient had temporarily been treated with oral corticosteroids for sicca symptoms two years before admission.

#### Diagnostic findings

Magnetic resonance (MR) imaging revealed extensive transverse myelitis reaching from the caudal medulla oblongata to level C7 (Figure 2A and B) as the cause of tetraparesis. Cerebrospinal fluid (CSF) showed mild lymphomonocytic pleocytosis and impairment of the blood-brain barrier. CSF culture was negative as were all polymerase chain reaction studies of the CSF for fungal and viral infection. Furthermore cytology of CSF was negative for malignancy. Identical oligoclonal bands in serum and CSF indicated systemic inflammation. Testing for human immunodeficiency virus (HIV) was negative. Anti-nuclear antibodies were elevated (1: 960) but all other tests for autoimmune antibodies were negative including aquaporin 4. The previous finding of positive SS-A antibodies was not replicated in our laboratory. This discrepancy is unusual but can be explained by different test sensitivities. The diagnosis of SS was confirmed according to consensus criteria by labial salivary gland biopsy, positive Schirmer's test and salivary gland scintigraphy

[10]. Erythematous macules and papulosquamous lesions characterized the clinical appearance of the skin lesions. For further examination, a skin biopsy was performed and showed psoriasiform dermatitis with aggregated neutrophilic granulocytes in parakeratotic foci (Figure 3, insets B and C) and exocytosis of neutrophils presenting as an intraepithelial pustule (Figure 3, inset A).

#### Differential diagnosis

Concerning the neurological differential diagnosis, there was no history of previous radiation to the spine or clinically apparent optic neuritis, aquaporin 4 antibodies were negative and there were no brain abnormalities suggestive of MS on magnetic resonance imaging (MRI). Furthermore, we could neither find evidence for an arterial occlusion, a compressive aetiology or a viral or fungal infection nor another connective tissue disease -especially leukocytoclastic vasculitis or lupus erythematosus. Subacute cutaneous lupus erythematosus (SCLE) as an important differential diagnosis of psoriasiform dermatitis was excluded since histological characteristics for SCLE (liquefactive degeneration of the basal layer, edema of the upper dermis, scattered interface, perivascular and periadnexal lymphocytic infiltrates) were absent. In synopsis of all clinical and serological findings we considered the extensive transverse myelitis to be SS-associated.



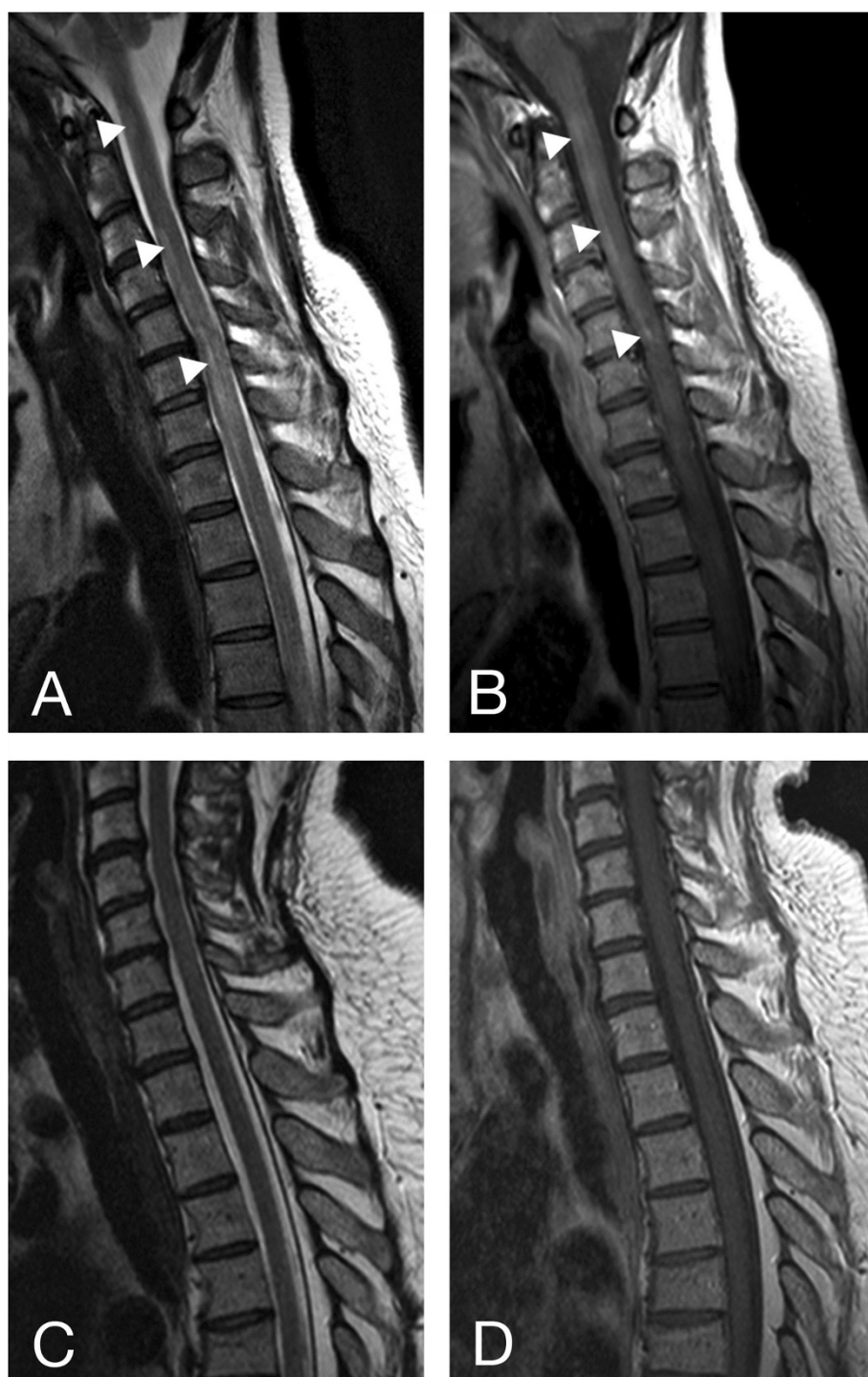

**Figure 2** Sagittal T2-weighted (A) and T1-weighted, gadolinium enhanced (B) MRI pictures: Confluent contrast-enhanced lesions in the cervical spinal cord extending to the caudal medulla oblongata (A and B, white arrows); no evidence of myelitis after cyclophosphamide therapy (C and D).

### Treatment and outcome

Due to the rapid worsening of the patient's condition and the evidence of severe demyelination on MRI we initiated seven sessions of plasmapheresis and simultaneous

corticosteroid pulse therapy (1 gr/d for 5 days followed by oral tapering). With this treatment regimen tetraparesis and dyspnoea gradually improved but generalized exanthema worsened. For long-term therapy we chose





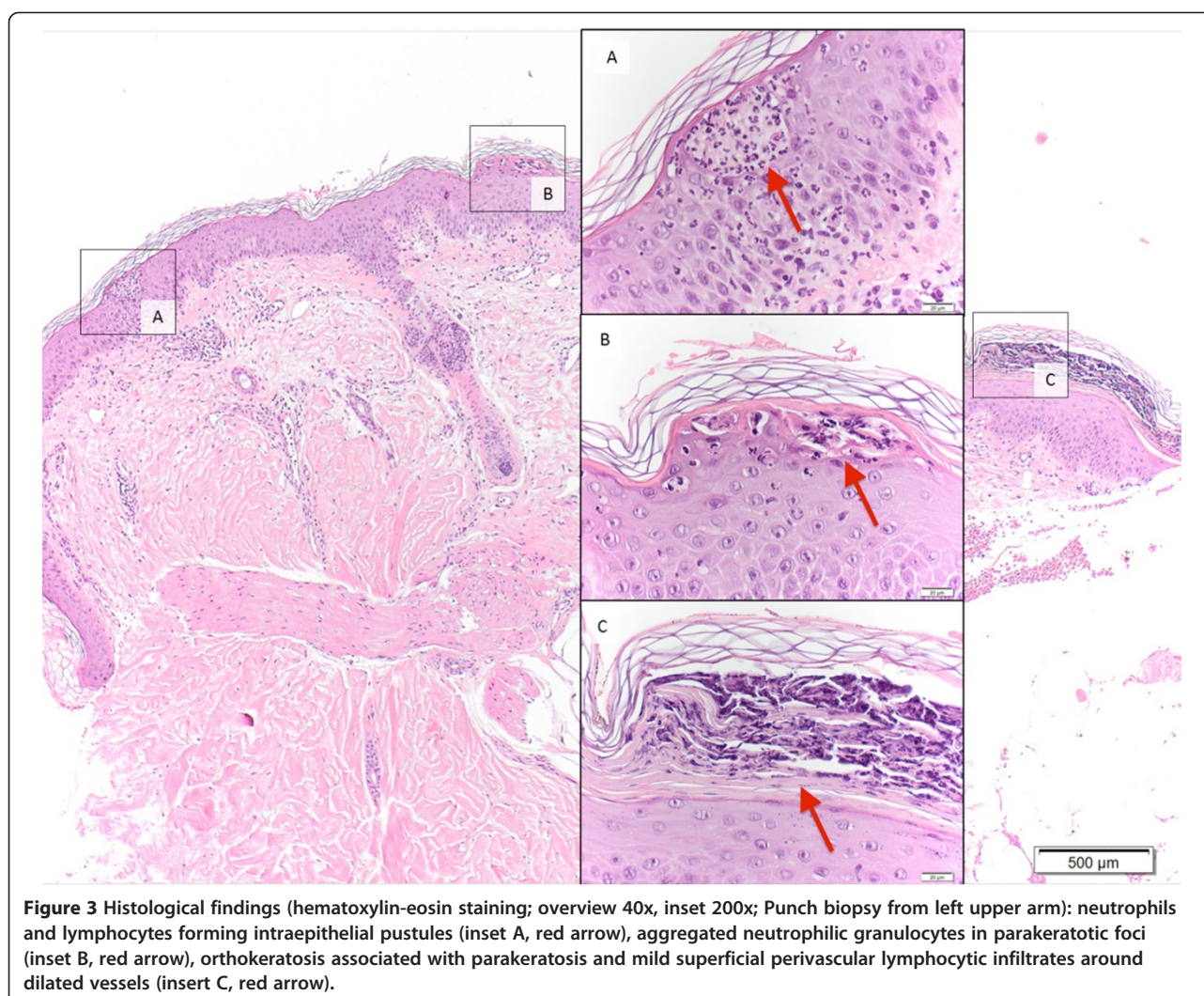

cyclophosphamide (8 cycles). When reaching the maximum cumulated dose of cyclophosphamide after 6 months we switched to rituximab (375 mg/m<sup>2</sup> every six months). Since then, the patient is regularly seen for the administration of rituximab and has had no relapse so far. The combination of plasmapheresis, corticosteroid pulse therapy and subsequent immunosuppression significantly improved the severe symptoms, but only an incomplete remission was achieved: while moderate paraparesis with decreased sensation of both legs and urinary retention remained (strength 3/5 bilaterally), generalized maculopapulosquamous exanthema, dyspnea and oculomotor impairment resolved completely. A follow-up MRI after cyclophosphamide therapy showed significant improvement and no evidence of myelitis (Figure 2C and D).

## Conclusion

We report a patient with biopsy-proven SS who presented with an acute rash, acute transverse myelopathy

and coincident cranial neuropathy. It is likely that the psoriasiform dermatitis represents a skin manifestation of SS. Hence, fulminant skin manifestations in SS may herald severe organ involvement and therefore require particular attention. Cutaneous manifestations of SS described to far are dry skin, immunological inflammatory conditions such as vasculitis and hypergammaglobulinaemic purpura. In rare cases, SS is associated with neutrophilic, granulomatous disorders. The pathogenetic relationship between neurological and dermatological manifestations remains elusive and needs further investigation. In particular, the role of circulating Th17 cells, which are known to play a major role in both Sjögren's syndrome and psoriasis needs to be clarified [11-13]. Following this, anti-interleukin-17 (anti-IL17) treatment could be an option for therapy. Of note recent findings demonstrate a T cell epitope mimicry between Sjögren's syndrome Antigen A (SSA)/Ro60 and skin bacteria [14].

Due to the lack of randomised-controlled studies, the optimal treatment of SS cases with central nervous system (CNS) involvement remains unclear. In our case, high dose corticosteroids, plasmapheresis and long-term immunosuppression with cyclophosphamide followed by rituximab was obviously effective in stopping the suspected autoimmune inflammation but could not reverse the neurological damage. Therefore, in any case of unclear myelopathy, the coincidence of skin manifestations and cranial neuropathies should serve as a red-flag for an autoimmune disorder and should result in further screening for autoimmune disorders including SS.

## Consent

Written informed consent was obtained from the patient for publication of this Case Report and any accompanying images. A copy of the written consent is available for review by the Editor-in-Chief of this journal.

## Abbreviations

anti-IL17: Anti-interleukin-17; CNS: Central nervous system; CSF: Cerebrospinal fluid; HIV: Human immunodeficiency virus; MRI: Magnet resonance imaging; SCL: Subacute cutaneous lupus erythematosus; SS: Sjogren's syndrome.

## Competing interests

The authors declare that they have no competing interests.

## Authors' contributions

CK and SW drafted the manuscript, DS helped with the follow-up examination of the patient, BS contributed the MR images, CTH and CA carried out the dermatological examination, RI, CTH and CK wrote the final version of the manuscript. All authors read and approved the final manuscript.

## Author details

<sup>1</sup>Department of Neurology, Klinikum rechts der Isar, Technische Universität, Ismaninger Strasse 22, Munich 81675, Germany. <sup>2</sup>Helmholtz Zentrum München, Institute of Human Genetics, Ingolstädter Landstrasse 1, Neuherberg 85764, Germany. <sup>3</sup>Department of Neuroradiology, Klinikum Rechts der Isar, Technische Universität München, Ismaninger Strasse 22, Munich 81675, Germany. <sup>4</sup>Department of Dermatology, Klinikum Rechts der Isar, Technische Universität München, Biedersteiner Strasse 29, Munich 80802, Germany. <sup>5</sup>Institute of environmental medicine, UNIKA-T, Technische Universität München, Munich 80802, Germany.

Received: 22 June 2013 Accepted: 18 August 2014

Published: 29 August 2014

## References

- Williams CS, Butler E, Roman GC: Treatment of myelopathy in Sjogren syndrome with a combination of prednisone and cyclophosphamide. *Arch Neurol* 2001, **58**:815–819.
- Delalande S, de Seze J, Fauchais AL, Hachulla E, Stojkovic T, Ferriby D, Dubucquoi S, Pruvot JP, Vermersch P, Hatron PY: Neurologic manifestations in primary Sjogren syndrome: a study of 82 patients. *Medicine* 2004, **83**:280–291.
- Feist E, Hermann KG, Dankof A: Vasculopathy in Sjogren's syndrome. *Z Rheumatol* 2009, **68**:305–311.
- Kittridge A, Routhouska SB, Korman NJ: Dermatologic manifestations of Sjogren syndrome. *J Cutan Med Surg* 2011, **15**:8–14.
- Rogers SJ, Williams CS, Roman GC: Myelopathy in Sjogren's syndrome: role of nonsteroidal immunosuppressants. *Drugs* 2004, **64**:123–132.
- Berkowitz AL, Samuels MA: The neurology of Sjogren's syndrome and the rheumatology of peripheral neuropathy and myelitis. *Pract Neurol* 2014, **14**:14–22.

- Yamamoto T, Katayama I, Nishioka K: Overlapping cases with psoriasis and Sjogren syndrome: a study of lymphocyte response to staphylococcal enterotoxin B. *J Dermatol Sci* 1996, **13**:212–218.
- Hansen A, Dörner T: Sjogren syndrome. *DER Internist* 2010, **51**:1267–1279. quiz 1280.
- Seror R, Sordet C, Guillemin L, Hachulla E, Masson C, Ittah M, Candon S, Le Guern V, Aouba A, Sibilia J, Gottenberg JE, Mariette X: Tolerance and efficacy of rituximab and changes in serum B cell biomarkers in patients with systemic complications of primary Sjogren's syndrome. *Ann Rheum Dis* 2007, **66**:351–357.
- Vitali C, Bombardieri S, Jonsson R, Moutsopoulos HM, Alexander EL, Carsons SE, Daniels TE, Fox PC, Fox RI, Kassan SS, Pillemer SR, Talal N, Weisman MH, European Study Group on Classification Criteria for Sjogren's S: Classification criteria for Sjogren's syndrome: a revised version of the European criteria proposed by the American-European Consensus Group. *Ann Rheum Dis* 2002, **61**:554–558.
- Eyerich S, Onken AT, Weidinger S, Franke A, Nasorri F, Pennino D, Grosber M, Pfäb F, Schmidt-Weber CB, Mempel M, Hein R, Ring J, Cavani A, Eyerich K: Mutual antagonism of T cells causing psoriasis and atopic eczema. *N Engl J Med* 2011, **365**:231–238.
- Fischer-Stabauer M, Boehner A, Eyerich S, Carbone T, Traidl-Hoffmann C, Schmidt-Weber CB, Cavani A, Ring J, Hein R, Eyerich K: Differential in situ expression of IL-17 in skin diseases. *Eur J Dermatol* 2012, **22**:781–784.
- Moriyama M, Hayashida JN, Toyoshima T, Ohyama Y, Shinozaki S, Tanaka A, Maehara T, Nakamura S: Cytokine/chemokine profiles contribute to understanding the pathogenesis and diagnosis of primary Sjogren's syndrome. *Clin Exp Immunol* 2012, **169**:17–26.
- Szymula A, Rosenthal J, Szczerba BM, Bagavant H, Fu SM, Deshmukh US: T cell epitope mimicry between Sjogren's syndrome Antigen A (SSA)/Ro60 and oral, gut, skin and vaginal bacteria. *Clin Immunol* 2014, **152**:1–9.

doi:10.1186/1756-0500-7-580

Cite this article as: Kurz et al.: Acute transverse myelitis and psoriasiform dermatitis associated with Sjogren's syndrome: a case report. *BMC Research Notes* 2014 **7**:580.

**Submit your next manuscript to BioMed Central and take full advantage of:**

- Convenient online submission
- Thorough peer review
- No space constraints or color figure charges
- Immediate publication on acceptance
- Inclusion in PubMed, CAS, Scopus and Google Scholar
- Research which is freely available for redistribution

Submit your manuscript at  
www.biomedcentral.com/submit

